Spring 2021, Vol 10, No 2

DOI: 10.22088/IJMCM.BUMS.10.2.133

The Role of Bone Marrow-Derived Mesenchymal Stromal Cells and Hesperidin in Ameliorating Nephrotoxicity Induced by Cisplatin in Male Wistar Rats

Khalid Mohamed Mazher¹, Osama Mohamed Ahmed², Hadeer Abdallah Sayed³, Taghreed Mohamed Nabil^{1*}

- 1. Department of Cytology and Histology, Faculty of Veterinary Medicine, Beni-Suef University, 62511, Beni-Suef, Egypt.
- 2. Physiology Division, Zoology Department, Faculty of Science, Beni-Suef University, 62521, Beni-Suef, Egypt.
- 3. Faculty of Veterinary Medicine, Beni-Suef University, 62511, Beni-Suef, Egypt.

Submmited 24 March 2021; Accepted 11 July 2021; Published 1 September 2021

Bone marrow-derived mesenchymal stromal cells (BM-MSCs) and antioxidants opened the way for many effective therapeutic experiments against damaged organs like kidneys. Nephrotoxicity is the main complication of chemotherapeutic drugs. Therefore, the present study aimed to investigate the efficacy of BM-MSCs and hesperidin to treat cisplatin-induced nephrotoxicity in rats. Fifty rats were divided into five equal groups of 10 each. Group-I served as a control group, group-II received a single dose of cisplatin (7.5 mg/kg) intraperitoneally to induce nephrotoxicity, group-III received a daily dose of hesperidin (40 mg/kg) orally for four weeks, and on the 5th day cisplatin was administered an hour before hesperidin administration. Group-IV consisted of cisplatintreated rats that were intravenously injected with 1x10⁶ BM-MSCs cells/rat once per week. Group V contained cisplatin-treated rats that received a combination of hesperidin and BM-MSCs with the same dosage regimes. After four weeks, serum and kidney samples were collected for biochemical, histological, and immunohistochemical examinations were performed. Cisplatin administered rats showed deteriorated biochemical parameters and severe degenerative changes in renal tissue. Both single and combined hesperidin and BM-MSCs treatments restored the renal biochemical parameters. Histologically, the renal tissues significantly improved in the BM-MSCs treated group in comparison with the hesperidin treated group. Moreover, combined treatment (i.e., group V) showed complete restoration of the normal architecture in the renal tissue. Our data suggest that the combined treatment of BM-MSCs and hesperidin has a potent renoprotective efficacy against cisplatin-induced nephrotoxicity rather than the single treatment.

Key words: Bone marrow-derived mesenchymal stromal cells, cisplatin, hesperidin, immunohistochemistry, nephrotoxicity, p53, apoptosis

^{*}Corresponding author: Taghreed Mohamed Nabil: Department of Cytology and Histology, Faculty of Veterinary Medicine, Beni-Suef University, Beni-Suef 62511, Egypt. E-mail: tagh_mhm24@yahoo.com

This work is published as an open access article distributed under the terms of the Creative Commons Attribution 4.0 License (http://creativecommons.org/licenses/by-nc/4). Non-commercial uses of the work are permitted, provided the original work is properly cited.

The kidney is the primary organ of the body performing vital functions to maintain hemostasis, regulate blood pressure, participate to detoxification and waste excretion. Therefore, the kidney is the main organ affected by toxic metabolites and excreted drugs, especially the chemotherapeutic agents resulting in kidney damage or nephrotoxicity (1).

Cisplatin or cis-diamminedichloroplatinum (II) is one the most effective chemotherapeutic drugs used to treat broad types of malignant tumors. However, cisplatin clinical use is greatly limited due to nephrotoxic complication (2). Cisplatin nephrotoxicity results from excessive reactive oxygen species (ROS) production, which induces oxidative stress leading to renal cytotoxicity, inflammation. and congestion (3).metabolites produced by cisplatin metabolism primarily damage renal tubular cells, resulting in DNA damage, mitochondrial dysfunction, and apoptosis. (4).The cisplatin-induced renal dysfunction is manifested by a significant increase of renal biochemical parameters such as urea and creatinine, and disturbance of electrolyte levels (5).

Under certain conditions, bone marrowderived mesenchymal stromal cells (BM-MSCs) can self-renew and differentiate into various functional cells. (6). The BM-MSCs' advantages of plasticity, ease of isolation from bone marrow, and multiplication into cell-derived colonies have opened a promising way of a novel therapeutic option of incurable and degenerative diseases (7). The therapeutic potential of BM-MSCs in acute renal failure is dependent on their ability to homing, engrafting, and differentiating the sites of damaged tissue. The homing occurs due to the interaction between the molecular signals released from the injured tissue as chemokines and receptors expressed on BM-MSCs (8). Thus, BM-MSCs accelerate the regeneration of the damaged tissue by promoting angiogenesis, stimulating mitosis, decreasing apoptosis, and reducing inflammation.

They can also regulate the immune response and secrete potent paracrine factors that promote structural and functional renal recovery. BM-MSCs are considered as free-radical scavenging cells that can reduce oxidative stress by releasing exosomes to prevent ROS accumulation (9).

Hesperidin, a natural flavonoid antioxidant, is found in citrus and has antibacterial, anticancer, anti-inflammatory, and anti-apoptotic properties (10). Due to its antioxidant activity it can attenuate oxidative stress by inhibiting free radical formation (11). The hesperidin antioxidant activity was attributed to its hydrogen-donating properties, which neutralize hydroxyl and superoxide free radicals. As a result, much interest has been drawn to hesperidin as a renoprotective compound against cisplatin-induced renal damage (12).

The current study aimed to assess the effects of BM-MSCs and hesperidin treatment alone or as a combination treatment to ameliorate cisplatin-induced nephrotoxicity and to restore renal structure and function in Wistar rats.

Materials and methods

BM-MSCs isolation, preparation, and culturing

The BM-MSCs were isolated as previously described (13, 14). Briefly, male albino Wistar rats (4 weeks old, 60-80 g body weight) were used to isolate BM-MSCs. Rats were euthanized by an overdose of inhaled isoflurane anesthetic (15). After sterilizing the whole-body surface with 70% ethyl alcohol, the hind limbs (femur and tibia) were dissected and cleaned thoroughly from the adherent tissues by using sterile instruments. The bones were stored on iced Petri dishes containing Dulbecco's modified Eagle's medium (DMEM) (Life Science Production, UK) supplemented with 1% penicillinstreptomycin mixture (Lonza, Belgium). BM-MSCs isolation and culturing were done under proper sterile conditions in a vertical laminar airflow cabinet (Biobase, China). After cutting the bones just below the bone marrow cavity, the bone

marrow cells were isolated by flushing with **DMEM** supplemented with 1% penicillinstreptomycin mixture. The bone marrow plug was then collected in a sterile 15 ml Falcon tube and centrifuged at 2000-3000 rpm for 3-5 min, and the step was repeated twice till obtaining a complete clear supernatant. The sediments were suspended in a complete DMEM medium supplemented with 15% fetal bovine serum (FBS) (Life Science Production, UK) (16). The viable cell counts were determined by staining them with 0.4% trypan blue solution and using a hemocytometer (17). The cellular suspensions were cultured in sterile 25 cm² cell culture flasks and incubated in a 5% CO2 humidified incubator (Biobase, China) at 37 °C. After 3-4 days incubation, the non-adherent cells were removed by replacing the old complete media with a sterile fresh one.

On the 8th day of incubation, the adherent cells (80-90% confluence) were washed twice by a sterile phosphate buffer saline (PBS) (Lonza, Belgium) to remove the excess FBS and trypsinized with 1.5 mL 0.25% trypsin/ 1 mM EDTA (Lonza, Belgium) at 37 °C for 2 min. The trypsin action was neutralized by adding 3-5 mL complete DMEM media to the suspension, followed by centrifugation and the clear supernatant was discarded. The cell

pellet was re-suspended in 1 ml DMEM, and the cell viability was tested again.

Morphological examination of BM-MSCs

BM-MSCs were examined under the inverted microscope to identify their characteristic fusiform shape and well-developed cytoplasmic processes (18).

Gene expression analysis by real-time quantitative PCR (RT-qPCR)

RNA was extracted from the cultured BM-MSCs using NucleoSpin RNA nucleic acids extraction kit (Macherey-Nagel, Germany). The cDNAs were synthesized from the mRNA by reverse transcription according to the manufacturer's instructions. Quantitative real-time PCR and data analysis were conducted using Step One real-time PCR Systromal (Applied Biosystromals, USA) and ViPrimePLUS One Step Taq RT-qPCR Green Master Mix I with ROX (SYBR Green Dye) (no. QLMM14-R) (Vivantis Technologies, Malaysia).

Ten μL of the master mix was prepared in 1x solution, and was added to 20 μL final volume containing 1 μL primers, 5 μL template cDNA, and 4 μL nuclease free water. Primers sequences specific for *CD105*, *CD73*, *CD34*, *CD45*, and the β -actin housekeeping gene were used (Table 1).

Table 1. Primers sequence for RT-qPCR.			
Gene		Primer 5' to 3'	Gene bank
CD105	Forward	GGCAGCTTCAACAACCATCA	XM_032900290.1
	Reverse	GGATGGACTAGATCGGAGCC	
CD73	Forward	TGTTGGGACCAGCAACTCAA	NM_021576.2
	Reverse	TTTGAGGCTCAGTGGTAGCC	
CD34	Forward	GCGAGGCTTTCAACACAACC	XM_032903804.1
	Reverse	ACTCCACTGTCTTGATTCCC	
CD45	Forward	TGTGAACATACGGATTGTGA	AF251010.1
	Reverse	ACTTTAACTTAACAAACTGC	
β-actin	Forward	TGACAGGATGCAGAAGGAGA	NM_031144.3
	Reverse	TAGAGCCACCAATCCACACA	

The thermal cycling profile of RT-qPCR was set as follows: an initial cycle at 55 °C for 10 min, followed by a cycle for 8 min at 95 °C, then 40 cycles at 95 °C for 10 s and 60 °C for 60 s. The data were expressed as cycle threshold (Ct). The relative quantification of each target gene was quantified according to delta-delta Ct calculation (2-ΔΔCt) as following:

 $\Delta\Delta Ct = [(Ct \text{ target, sample})- (Ct \text{ ref, sample})]-$ [(Ct target, control)- (Ct ref, control)] where:

Ct target, control = Ct value of gene of interest in control DNA.

Ct ref, control = Ct value of reference gene in control DNA.

Ct target, sample = Ct value of gene of interest in the tested sample.

Ct ref, sample = Ct value of reference gene in the tested sample.

Animals

Adult male albino Wistar rats (Rattus norvegicus) weighing 150-200 g were used. The rats were obtained from the Egyptian Company for the Production of sera and vaccines (Vacsera, Egypt). Animals were raised at the Faculty of Veterinary Medicine, Beni-Suef University, Egypt, in well-ventilated standard plastic cages, and maintained under standard laboratory conditions of controlled temperature (24±1 °C), humidity (50±5%), and 12:12 h light: dark cycle throughout the experiment. Food and water were provided ad libitum. Rats were kept for one week as an adaptation period before starting the experiment. Every effort was made to minimize the pain and animal suffering. All experimental procedures were conducted under the guidelines of the Institutional Animal Care and Use of Ethics Committee of Faculty of Veterinary Medicine, Beni-Suef University, Egypt (Ethical Approval Number: BSU/IACUC /2020/108)

Experimental design

Fifty healthy rats were divided into five equal groups (10 rats/group). Group-I served as control

group and received carboxymethyl cellulose (CMC) (Sigma-Aldrich, USA) 1%, once daily via oral gavage for 4 weeks, and a single 1 ml distilled water intraperitoneally (IP) on the 5th day of treatment (19), group-II received a single dose of cisplatin (7.5 mg/kg) IP to induce nephrotoxicity, group-III received a daily dose of hesperidin in CMC 1% (40 mg/kg) orally (20) for 4 weeks and on the 5th day of administering hesperidin, cisplatin (7.5 mg/kg) was administered IP an hour before hesperidin administration. Group-IV (cisplatintreated and BM-MSCs treated group) received distilled water orally once a day for 4 weeks, a single cisplatin dose (7.5 mg/kg) intravenously on the 5th day, and then was injected with 1x106 BM-MSCs cells/rat (BM-MSCs with ≥ 95% cell viability were used) once per week starting from the 6th day till 4 weeks (13). Group V (cisplatin treated hesperidin/BM-MSCs received group) and hesperidin and cisplatin as group III and were concomitantly administered BM-MSCs as group IV the day after cisplatin injection.

At the end of the experiment (i.e. 4 weeks), venous blood samples were collected from rats under isoflurane anesthesia for measuring the biochemical parameters. Kidney tissues were obtained from euthanized rats for histological and immunohistochemical examination.

Determination of serum creatinine and urea levels

The serum creatinine and urea levels were measured by the colorimetric method utilizing Diamond reagents Kits (Diamond Diagnostic Chemical Company, Egypt) (21).

Determination of serum sodium and potassium levels

Serum sodium and potassium levels were determined by Spectrum-Diagnostics Sodium reagents (Spectrum Diagnostics, Egypt) using the colorimetric method (22).

Histological and histochemical examination

Collected kidneys were dissected, washed with

physiological saline solution, cut into small pieces, and fixed in 10% neutral buffered formalin. The fixed tissues were dehydrated in ascending alcohol grades, cleared in xylol, impregnated, and embedded in Paraplast®. Paraplast blocks were sectioned at 4-5 µm thin layers, then stained with hematoxylin and eosin (H&E) to examine the general histological structure, periodic acid - schiff (PAS) for demonstration of the mucopolysaccharides, and bromophenol blue to demonstrate the total protein content. Staining procedures were performed as outlined by Suvrna et al. (23). Kidney sections were examined and photographed using Leica binuclear research microscope (Leica, Hannover, Germany) attached with Canon digital camera (Canon, Japan).

The morphometric analysis was performed under light microscopy. For semiquantitative analysis of the severity of histopathological changes of the kidney, ten high-magnification (×400) fields of the cortex and medulla were randomly selected. Kidney damage was defined as glomerular atrophy, tubular epithelial vacuolar degeneration, desquamation, loss of brush border, hyaline cast formation, infiltration of inflammatory cells, and vascular congestion. Kidney histological changes were scored from (0-4) with the following semiquantitative scale: 0: no histological changes and the tissues appeared normal; 1: histological changes in less than 25% studied microscopic domains; 2: histological changes in 26-50% studied microscopic domains; 3: histological changes in 51studied microscopic domains; and 4: histological changes in more than 75% studied microscopic domains (24).

Immunohistochemistry

The p53 protein immunohistochemical staining was performed using the avidin-biotin-peroxidase method (25). Briefly, the tissue sections were deparaffinized and rehydrated using xylene and alcohol, respectively, and were then boiled in 10 mM sodium citrate (pH 6) for 8-15 min to

retrieve antigens. The tissues were then immersed in 3% hydrogen peroxide for 15 min at room temperature to block endogenous peroxidase activity, followed by washing in double-distilled water and phosphate-buffered saline with 0.05% Tween® 20 (PBST). After that, the sections were incubated with a 1:20 dilution of p53 mouse monoclonal antibody (Invitrogen, Thermo Fisher Scientific, USA) for 1 h at room temperature. After intense washing by PBST, the slides were incubated with HRP-conjugated secondary antibody (Thermo Scientific, USA) and rinsed again with PBST. Finally, the 3.3-diaminobenzidine (DAB) solution (Dako, Denmark) was added, then the slides were rinsed with tap water and counterstained with Mayer's hematoxylin, dehydrated, and mounted. The negative control sections were processed similarly but without adding the primary antibody. The p53 protein expression in the immunostained sections was examined under a light microscope. The brown color immunostaining determined the positive reaction in the cytoplasm and nucleus.

Quantification of histochemical and immunohistochemical staining

Ten different areas of each PAS, bromophenol blue, and p53 stained images (X400)/ each group was analyzed by the Image J software (National Institute of Health, Bethesda, Maryland, USA), to estimate PAS, bromophenol blue color intensity, and p53 immunopositivity of the renal tissue in different experimental groups.

Statistical analysis

The obtained data were expressed as mean ±SEM (n=10), and all values were analyzed by SPSS Version 25 software package (SPSS, Inc., USA) using one-way ANOVA followed by Duncan's test post hoc analysis. P values <0.05 were considered as significant.

Results

RT-qPCR was performed to characterize the isolated BM-MSCs. BM-MSCs showed a high

expression of specific markers of bone marrow derived stromal cells (CD73 and CD105) and weak expression of CD45 and CD34 (hematopoietic markers) (Figure 1F).

Histological and histochemical investigations

The microscopic examination of the control rat kidney stained with H&E revealed normal renal corpuscles and tubules. The renal corpuscles had

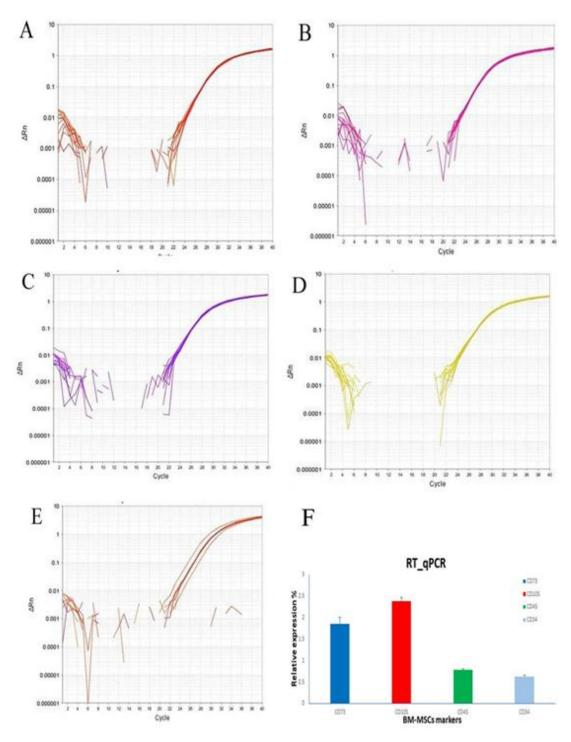

Figure 1. Real-time quantitative PCR (RT-qPCR) amplification plot curves for *in vitro* expression profile of BM-MSCs markers. A) CD73 (red plot); B) CD105 (pink plot); C) CD45 (purple plot); D) CD34 (yellow plot); E) β-actin;F: gGene expression data analysis of BM-MSCs markers (CD73, CD105, CD45, and CD34) in relation to β-actin as a housekeeping gene. Data are expressed as mean \pm standard error.

well definitive glomeruli (glomerular tufts) surrounded by a well-organized double layer of Bowman's capsule. The outer parietal layer was lined by simple squamous epithelium while podocytes and mesangial cells lined the inner visceral layer; the space between both layers is called the urinary space (Bowman's space). The renal tubules appeared with the typical proximal convoluted tubules pattern, distal convoluted tubules, and collecting ducts. The proximal convoluted tubules were small-sized in diameter, with narrow lumina, and lined by pyramidal cells with apical brush borders. The cytoplasm was deeply acidophilic, containing rounded vesicular nuclei. The distal convoluted tubules were largesized in diameter, with wide lumina and lined by simple cuboidal epithelium with rounded central vesicular nuclei surrounded by lightly stained acidophilic cytoplasm. The loop of Henle's and collecting ducts of the renal medulla lined with simple squamous to cuboidal epithelium with flattened to rounded vesicular nuclei, respectively (Figure 2 A, B).

However, the examined renal sections of the cisplatin-treated rats (group II) showed severe degenerative changes in the renal corpuscles and tubules. Most renal corpuscles appeared with atrophied glomeruli with prominent wide urinary space, nuclear pyknosis in podocytes and mesangial cells, irregularity, and partial loss of the parietal layer of Bowman's capsule. Moreover, pronounced loss of the renal tubule's cellular architecture was observed. The affected tubular epithelial cells exhibited swelling, cytoplasmic vacuolations, and hydropic degeneration with pyknotic nuclei in addition to partial and complete loss of the apical brush borders. Some renal tubules showed dilatation with acidophilic hyaline materials in their lumina. Also, there were intense pericorpuscular and peritubular lymphocytic infiltrations in addition to marked congestion in the glomerular tufts and all cortical blood vessels (Figure 2 C, D).

In the hesperidin-treated rats (group III), most renal corpuscles appeared with intact glomeruli and Bowman's capsules. Nearly all tubular epithelial cells had vesicular nuclei and few cytoplasmic vacuolations. On the other hand, moderate interstitial infiltration of inflammatory cells and congestion in the glomerular tuft and renal blood vessels were present (Figure 2E). Interestingly, the BM-MSCs treated rats (group IV) showed a progressive renal tissue improvement in renal corpuscles and renal tubules. A marked decrease in the infiltrated inflammatory cells was also observed compared to that in the hesperidin-treated rats (group III); however, mild vascular congestion was still noticed (Figure 2F).

The combined treatment with hesperidin and BM-MSCs (group V) showed a marked improvement of the renal tissue. It appeared similar to the control group with a pronounced absence of inflammatory cells and congestion. The renal tubules and corpuscles recovered their normal architecture with preserved brush borders of the tubular cells and the parietal layer of Bowman's capsule (Figure 2G).

Figure 2H demonstrates the scoring results of the histopathological changes of the kidney in different experimental groups. There was a significant increase (P <0.05) in pathological changes in the cisplatin intoxicated group in comparison with the control and other treated groups. Renal pathological changes significantly decreased (P < 0.05) in the BM-MSCs-administered group in comparison with the hesperidin-treated group. Moreover, substantial recovery of the renal architecture was observed in the group that received the combined treatment in comparison with those that were administered with hesperidin or BM-MSCs separately, and was non-significantly different from the control group. The PAS technique demonstrated mucopolysaccharides in the renal sections of the control group with a strong reaction to the PAS at the brush border, basement

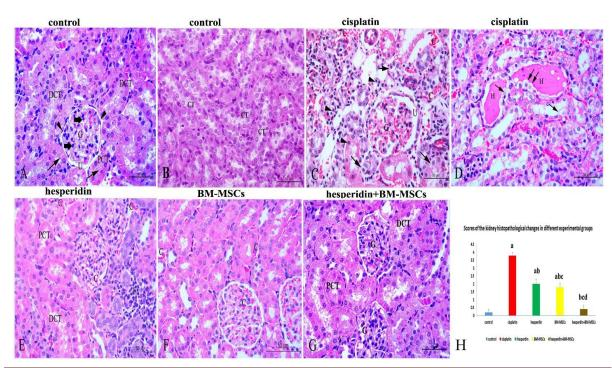

Figure 2. Representative hematoxylin and eosin staining, and scores for renal injury. A and B: Kidney sections of control rats; A) The renal cortex appeared with normal renal architecture including renal corpuscles with normal glomerulus (G), normal Bowman's capsule having well-developed outer parietal layer lined with simple squamous epithelium (arrowheads), and inner visceral layer lined by podocytes and mesangial cells (thick arrows) separated by a urinary space (U). The renal tubules had the typical characteristics features of proximal convoluted tubules (PCT) and distal convoluted tubules (DCT) with prominent apical brush borders (thin arrows); B) The renal medulla, which was lined with simple cuboidal cells and had normal collecting tubules (CT), had rounded vesicular nuclei and acidophilic cytoplasm; C and D: kidneys of cisplatin-treated rats; C) The renal cortex showed severe degenerations, renal corpuscles with atrophied glomeruli (G) and a wide urinary space (U), cytoplasmic vacuolations and hydropic degenerations (arrows), nuclear pyknosis (arrowheads) and loss of the apical brush borders of the renal tubular epithelium, glomerulus and cortical blood vessel congestion (C), and diffuse lymphocytic infiltrations; : the renal medulla shows dilatations and cellular degenerations (arrows) of the renal tubules and their lumina filled with acidophilic hyaline materials (H); E: the kidneys of hesperidin administered rats show that most renal corpuscles have intact glomeruli and Bowman's capsules and the epithelial cells of proximal tubules (PCT) and distal tubules (DCT) exhibit vesicular nuclei and few cytoplasmic vacuolations despite the presence of vascular congestion (C) and lymphocytic infiltration (F); F) The kidneys of BM-MSC-treated rats had improved renal tissue with a marked decrease in lymphocytic infiltrations. However, some congestion in glomerular tufts and blood vessels (C) was present; G: the kidneys of hesperidin and BM-MSCs-treated rats (combined treatment) showed complete regeneration of renal tissue that looked similar to the control group with normal renal corpuscles with normal glomerulus (G), proximal tubules (PCT), and distal tubules (DCT) with absence of inflammatory cells and congestion; H: the bar graph shows the scores of the pathological changes. Results are expressed as means \pm SD with dissimilar superscript letters (significantly differing at P < 0.05); a: significantly different from the control group; b: significantly different from the cisplatin administered group; c: significantly different from hesperidin -treated group; d: significantly differ from BM-MSCs -treated group. Scale bar: $50~\mu m$

membrane of the renal tubules, and the basal lamina of renal corpuscle that appeared with dense magenta coloration (Figure 3A). In the cisplatin-treated rats (group II), the degenerated renal tubules appeared with partial or complete loss of the brush borders, which were negatively reacting with PAS. However, the renal corpuscles and tubule's basement membrane showed weak to moderate reaction (Figure 3B).

Moderate improvement of the mucopolysaccharides was observed in the renal sections of hesperidin-treated rats (group III). Some renal tubule's brush borders moderately reacted with PAS (Figure 3C). In the BM-MSCs treated rats (group IV), the renal tissue's mucopolysaccharides significantly improved in comparison with the hesperidin-treated rats (group III). The renal basement membranes and brush borders showed a marked increase in PAS reaction intensity from moderate to strong reaction (Figure 3D). The combined hesperidin and BM-MSCs treatment (group V) renal tissues reattained to a great extent the intense PAS-positive reaction, which was similar to the control group (Figure 3E) with

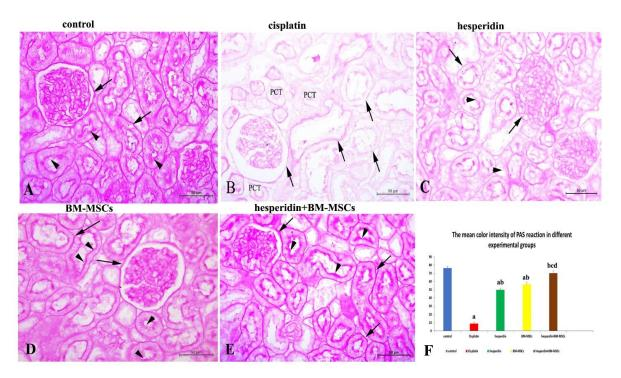

Figure 3. Representative photomicrographs of renal tissues submitted to PAS staining for mucopolysaccharides evaluation. A) Control rat kidney showed an intense PAS positive reaction (intense magenta) in the brush border (arrowheads) and the basement membrane of the renal tubules, as well as the basal lamina of the renal corpuscle in the control rat kidney (arrows); B) Cisplatin-treated rats showed a negative PAS reaction with loss of the brush border of the proximal tubules (PCT), while the basement membrane of the renal corpuscle and renal tubules were moderately reacting (arrows); C) Hesperidin-treated rats kidneys exhibited a mild to moderate PAS reaction of the brush border (arrowheads) and basement membrane of the renal tubules and the basal lamina of the renal corpuscle (arrows); D) BM-MSCs-treated rat's kidneys showed a moderate to strong PAS positive reaction in the brush border (arrowheads) and basement membrane of the renal tubules and renal corpuscles (arrows); E) Hesperidin and BM-MSCs treated rats kidneys having an intense PAS reaction similar to the control group in the brush border (arrowheads) and basement membrane of the renal tubules and the renal corpuscle (arrows); F) The bar graph shows the mean color intensity of PAS reaction in different experimental groups. Results were expressed as means \pm SD with dissimilar superscript letters (significantly differing at P < 0.05); a: significantly different from the control group; b: significantly different from the cisplatin administered group; c: significantly different from hesperidin -treated group, d: significantly different from BM-MSCs -treated group. Scale bar: 50 μ m.

preserved tubular brush borders and basement membranes of the renal corpuscles and tubules.

The mean color intensity of the PAS reaction in different experimental groups is represented in Figure 3F. A significant decrease (P < 0.05) in the color intensity of the PAS reaction was noticed in the cisplatin-administered group in comparison with the control group and other treated ones. There significant difference between hesperidin and BM-MSCs treated groups. Moreover, the PAS intensity reaction significantly increased (P < 0.05) in the combined-treatment group in comparison with the groups that received hesperidin or BM-MSCs separately. A complete restoring of renal cytoplasmic carbohydrates occurred after applying the combined treatment with no significant difference in comparison with the control group.

The total protein content was screened using the bromophenol blue method. Kidney sections of control rats (group I) revealed normal total protein content in the cellular cytoplasm of renal tubules, mesangial cells and podocytes, which were stained deep blue (Figure 4A). The cisplatin-treated rats (group II) renal tissues showed a significant reduction of the total protein content in the cytoplasm of affected cells indicated by faint blue staining (Figure 4B). In contrast, kidneys in both single treatments with either hesperidin (group III) or BM-MSCs (group IV) showed moderate staining affinity of the cell lining renal tubules and corpuscles (Figure 4C, D). In the combined

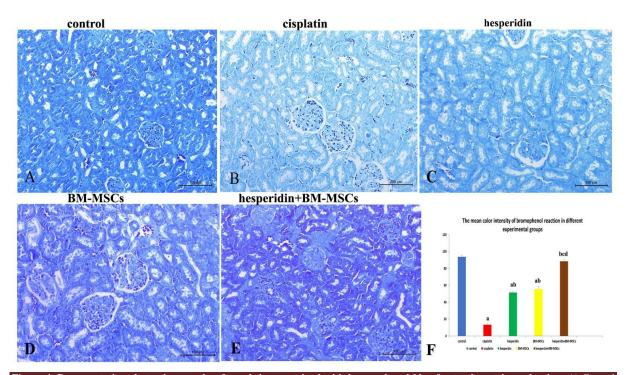

Figure 4. Representative photomicrographs of renal tissues stained with bromophenol blue for total protein evaluation. A) Control rat's kidneys have normal protein content, as evidenced by dense blue staining of renal corpuscles and renal tubules; B) Cisplatin-treated rat's kidneys have a marked decrease in protein content, as indicated by a faint blue reaction of the tubular cells and glomeruli; C) Hesperidin-treated rats kidneys have a moderate improvement in protein content, as evidenced by a moderate staining affinity of tubular cells; D) BM-MSCs-treated rats kidneys have a marked increase in protein content, as evidenced by moderate to strong blue staining of the renal tissue; E: hesperidin and BM-MSCs treated rats kidneys showed pronounced improvement in protein content with intense blue staining; F) The bar graph shows the mean color intensity of bromophenol blue in different experimental groups. Values are expressed as mean \pm SD with dissimilar superscript letters (significantly differing at P < 0.05); a: significantly different from the control group; b: significantly different from the cisplatin administered group; c: significantly different from hesperidin-treated group; d: significantly different from BM-MSCs -treated group. Scale bar: 100 µm.

treatment with hesperidin and BM-MSCs (group V), the total protein content significantly improved in the renal corpuscles and tubular cells, as indicated by a strong staining affinity similar to the control group (Figure 4E).

Figure 4F demonstrates the morphometric analysis of the mean color intensity of the bromophenol blue reaction in different experimental groups. There was a significant decrease (P <0.05) in the color intensity of the bromophenol blue reaction in the cisplatinadministered group in comparison with the control group and other treated groups. No significant difference was present between the hesperidin, and **BM-MSCs** treated groups. Moreover, bromophnol blue intensity reaction significantly increased (P <0.05) in the combined-treated group in comparison with the groups that received

hesperidin or BM-MSCs separately. A complete restoring of the total proteins was occurred after the combined treatment.

Immunohistochemistry of p53

The p53 protein immunohistochemistry of renal tissues showed that most renal corpuscular and tubular epithelial cells of the control group (group I) exhibited a weak reaction for the p53 However, (Figure 5A). response in nephrotoxicity induced by cisplatin treatment (group II), a progressive and robust reaction to the p53 was noticed, with a widespread brown color in the affected renal cells (Figure 5B). The immunostained sections of the hesperidin-treated rats (group III) showed moderate reaction (Figure 5C), while the BM-MSCs treated rats (group IV) renal tissues reacted weakly in comparison with the cisplatin group (Figure 5D). The combined

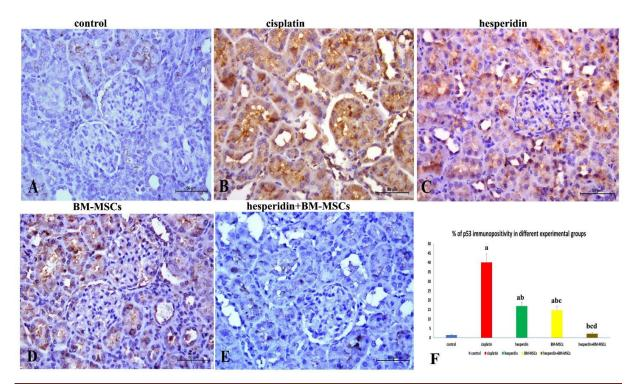

Figure 5. p53 immunostaining of kidney sections. A) Very few apoptotic (p53 positive) cells were present in the renal corpuscle cells and tubules in the control rat group, there are; B) cisplatin-treated rats exhibited very strong immunoreactivity with p53, which is manifested by a widespread dark brown color; C) hesperidin-treated rats exhibit moderate p53 immunoreactivity in the tubular cells; D) the BM-MSC-treated rat group exhibited weak immunoreactivity to p53; E: p53 immunostaining is barely detectable in the kidneys of hesperidin and BM-MSCs treated rat group; F: the bar graph shows the percentage of p53 immunopositivity in different experimental groups. Data are expressed as mean \pm SD with dissimilar superscript letters (significantly differing at P < 0.05); a: significantly different from the control group; b: significantly different from the cisplatin administered group; c: significantly different from hesperidin-treated group; d: significantly different from BM-MSCs-treated group. Scale bar: 50 μm.

treatment with hesperidin and BM-MSCs (group V) showed a marked decrease in the renal apoptotic cells. The renal corpuscles and tubular cells reacted weakly to the p53 antibody (Figure 5E). Figure 5F shows the morphometric analysis of the percentage of p53 immunopositive apoptotic cells in different experimental groups. The rate of immunopositive p53 apoptotic cells is significantly higher (P < 0.05) in the cisplatin-administered group in comparison with the control and other treated groups. A significant decrease in immunopositive apoptotic cells (P < 0.05) in the BM-MSCs-treated group was observed in comparison with the hesperidinadministered group. Moreover, the immunopositive apoptotic cells significantly decreased (P < 0.05) in the combined treated group in comparison with the single treated ones, while no significant difference with the control group was observed.

Evaluation of biochemical parameters related to

renal functions

Figure 6 demonstrates the effect of BM-MSCs and hesperidin treatments on the renal function parameters in cisplatin-treated rats. There was a significant increase in serum urea, creatinine, and potassium levels in the cisplatin-treated group (P <0.05) in comparison with the control group. In contrast, treatment of cisplatin-induced nephrotoxicity with hesperidin, BM-MSCs, and their combination for four weeks significantly reduced the serum urea and creatinine levels (P < 0.05) in comparison with the cisplatin-treated group (Figure 6A, B, and D). The serum sodium level exhibited a significant decrease in the cisplatin-treated group (P < 0.05) in comparison with the control group. However, a significant elevation of the sodium levels was noticed (P < 0.05) in the hesperidin,

BM-MSCs, and their combination treatment (Figure 6C)







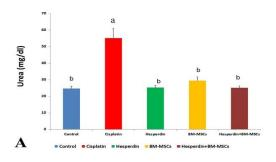

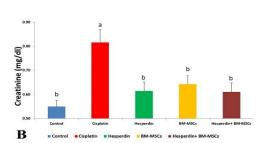

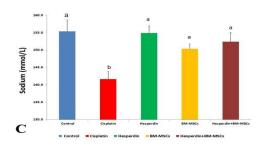

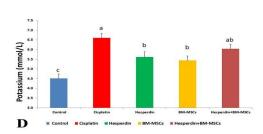

Figure 6. Figure 6. The effect of BM-MSCs and/or hesperidin on serum biochemical parameters after cisplatin-induced nephrotoxicity. A) Urea; B) Creatinine levels; C) sodium levels; D) Potassium levels. The data are presented as mean \pm standard error (N=6). The mean values with different superscript symbols differ significantly (P <0.05).

Discussion

The current study revealed that hesperidin, BM-MSCs, or hesperidin and BM- MSCs administration significantly reduced the nephrotoxic effect of cisplatin. Moreover, co-administration of hesperidin and BM-MSCs had the most potent ameliorative impact on restoring the damaged renal tissue.

The present study showed that cisplatin intoxication induced renal dysfunction as indicated by significant altered renal biochemical parameters, including blood urea, creatinine, potassium, and sodium levels (5). The biochemical findings were supported by the severe alteration of the renal architecture induced by cisplatin injection. Severely degenerated tubular epithelial cells, dilated renal tubules with intraluminal cast formation, atrophied glomeruli with wide urinary spaces, interstitial lymphocytic infiltrations, and congestion glomerular renal blood vessels were observed (26). Additionally, significant depletion of the mucopolysaccharides cytoplasmic content was confirmed by a weak PAS reaction and faint bromophenol blue staining (27). Our study confirmed the apparent apoptotic effect caused by cisplatin administration in kidney as detected by the strong immunopositivity reaction for p53 (4). Some studies reported that the tubular cell apoptosis and renal toxicity caused by cisplatin are due to the massive production of proinflammatory cytokines, including TNF-α (28). The apoptotic effect was more intense in the renal tubules, mainly proximal convoluted tubules, of the high because concentration of mitochondria and their functional role in concentration and reabsorption processes (27). Therefore, the renal tubules are the primary target for cisplatin-induced oxidative stress and activate apoptosis pathways (29). The massive production of ROS, free radicals, and inflammatory cytokine increase of oxidative stress act directly on the renal tubular cell components leading to cytotoxicity, tubular mitochondria damage, tubular transport system disturbances, protein synthesis inhibition, and DNA injury (28).

The imbalance between oxidant-antioxidant statuses caused by cisplatin has led several studies

to recommend providing exogenous natural antioxidants to enhance the renal antioxidant defense system, and protect kidneys from nephrotoxicity (30,31). Several studies investigated the administration of exogenous antioxidants, especially the natural type, to enforce the renal antioxidant defense and avoid nephrotoxicity induced by nephrotoxic drugs (32). It is generally accepted that natural antioxidants significantly improve or prevent nephrotoxicity by trapping destructive free radicals and inhibiting inflammation (31).

In the current study, the treatment of cisplatinintoxicated rats with hesperidin antioxidant substantially improved the renal biochemical parameters in comparison with the cisplatin- treated group similar to the findings of Kumar et al. (30). Regarding the histopathological findings, the degenerative changes in renal corpuscles and tubules decreased while cytoplasmic mucopolysaccharides and protein content were restored. Additionally, moderately vascular congestion and lymphocytic infiltrations persisted. Our results coincide with previous studies that demonstrated that the antioxidant therapy using flavonoids, including hesperidin, Vitamin C, or selenium had a partial inhibitory effect on the cisplatin-induced oxidative stress in the kidney (33). The antioxidant effect of hesperidin is achieved by decreasing the ROS reaction by scavenging free radicals and chelating metals and converting them into non-toxic end products (12). Our study suggested that hesperidin showed nephroprotective capacities because of antioxidant properties.

The use of BM-MSCs is a promising therapeutic strategy for repairing renal damage and restoring kidney function and structure (34). The BM-MSCs used in this work were characterized before being used in the experimental study. The prepared stem cells were spindle shaped with few and short cytoplasmic processes as previously

described (14). Their marker expression profiles were confirmed by quantitative real-time PCR analysis of *CD105*, *CD73*, *CD34*, and *CD45*. The cultured BM-MSCs highly expressed *CD73* and *CD105* (mesenchymal stromal cells) and lowly expressed *CD34* and *CD45* (hematopoietic) marker genes (35), confirming their biological characteristics.

The BM-MSCs treatment alone after cisplatin administration (group IV) improved the renal biochemical parameters but with no significant difference was observed in comparison with the group that received hesperidin only. In contrast, the renal architecture was significantly retrieved in comparison with rats that received hesperidin only. BM-MSCs treated rats showed marked disappearance of inflammatory cells, decreased vascular congestion, reduced cellular apoptosis (i.e., less expression of p53). Our data supported the previous studies that showed a pivotal role of the BM-MSCs in kidney repair due to their ability to home the injured kidney, secrete anti-inflammatory cytokines, and their easy differentiation into functional tubular epithelial cells (36). Furthermore, the BM-MSCs showed the ability to prevent the cisplatin-induced pathological of process nephrotoxicity early, and reduce lipid peroxidation, which enhances the kidneys' histological and functional regeneration (37).

New strategies are directed to enhance the treatment efficacy of BM-MSCs (38), and to overcome the low survival ratio of the transplanted stromal cells induced by their insufficient resistance against the oxidative and inflammatory stresses at the injured sites (31). Due to their insufficient resistance to oxidative and inflammatory stresses at the damaged sites, the transplanted stromal cells have low survival ratios, which is the crucial problem affecting stromal cell therapy (31). Hence, our results further confirm that the antioxidant pretreatments is able to significantly increase the stromal cell longevity, viability, and repair efficacy

(6). Studies showed that the treatment of diabetic rats with hesperidin and BM-MSCs together was the most potent approach in ameliorating deteriorated lipid profile, heart and kidney functions (13). Also, antioxidant preconditioning could effectively improve the therapeutic effect of adipose-derived mesenchymal stem cell therapy for liver fibrosis (39).

Interestingly, the current study showed that the pre-treatment of cisplatin-treated rats with hesperidin antioxidant followed by BM-MSCs injection remarkably improved the kidney function and renal architecture. All treatments, either separately or in combination, improved the renal function parameters after cisplatin administration with no significant differences. However, according to our histological assessment, we noticed a substantial restoration of the renal architecture compared to the single treatment, which became similar to the control group (40).

Therefore, the current study revealed that combined treatment of hesperidin and BM-MSCs has the most significant restoring effect against the cisplatin nephrotoxicity than using them separately.

In conclusion, the cisplatin-induced nephrotoxicity and biochemical renal parameters imbalance was significantly improved by the treatment with BM-MSCs, hesperidin, and their combination. Based the histological, on histochemical and immunohistochemical results, the combination of BM-MSCs and hesperidin was the most effective approach in curing cisplatininduced nephrotoxicity in rats. The pre-treatment of hesperidin antioxidant significantly improved the BM-MSCs therapy for cisplatinnephrotoxicity, suggesting this approach to enhance the stromal cell therapeutic efficacy.

Acknowledgments

This research did not receive any specific grant from funding agencies in the public, commercial, or non-profit sectors.

Conflict of Interest

The authors declare that they have no conflict of interest.

References

- Malyszko J, Kozlowska K, Kozlowski L, et al. Nephrotoxicity of anticancer treatment. Nephrol Dial Transplant 2017;32: 924-36.
- Aldossary SA. Review on Pharmacology of Cisplatin: Clinical Use, Toxicity and Mechanism of Resistance of Cisplatin. Biomed Pharmacol J 2019;12:7-12.
- 3. Manohar S, Leung N. Cisplatin nephrotoxicity: a review of the literature. J Nephrol 2018;31:15-25.
- 4. Mi XJ, Hou JG, Wang Z, et al. The protective effects of maltol on cisplatin-induced nephrotoxicity through the AMPK-mediated PI3K/Akt and p53 signaling pathways. Sci Rep 2018:8:15922.
- 5. Zhao Y, Dai W. Effect of phloretin treatment ameliorated the cisplatin-induced nephrotoxicity and oxidative stress in experimental rats. Pharmacogn Mag 2020;16:207-13.
- Shaban S, El-Husseny MWA, Abushouk AI, et al. Effects of Antioxidant Supplements on the Survival and Differentiation of Stem Cells. Oxid Med Cell Longev 2017;2017:5032102.
- Aly RM. Current state of stem cell-based therapies: an overview. Stem Cell Investig 2020;7:8.
- 8. Wang G, Zhang Q, Zhuo Z, et al. Enhanced Homing of CXCR-4 Modified Bone Marrow-Derived Mesenchymal Stem Cells to Acute Kidney Injury Tissues by Micro-Bubble-Mediated Ultrasound Exposure. Ultrasound Med Biol 2016;42:539-48.
- Pan B, Fan G. Stem cell-based treatment of kidney diseases.
 Exp Biol Med (Maywood) 2020;245:902-10.
- Abotaleb M, Samuel SM, Varghese E, et al. Flavonoids in Cancer and Apoptosis. Cancers (Basel) 2018;11.
- 11. Mesallam DIA, Atef M. Hesperidin: a New Approach to Ameliorate Diazinon Induced Hepatotoxicity in Adult Male Albino Rats. Zagazig Journal of Forensic Medicine 2020; 18:24-38.
- Kaltalioglu K, Coskun-Cevher S. Potential of morin and hesperidin in the prevention of cisplatin-induced nephrotoxicity.
 Ren Fail 2016;38:1291-9.
- 13. Ahmed OM, Hassan MA, Saleh AS. Combinatory effect of hesperetin and mesenchymal stem cells on the deteriorated lipid profile, heart and kidney functions and antioxidant activity in

Anti-nephrotoxic effect of mesenchymal stromal cells and hesperidin

- STZ-induced diabetic rats. Biocell 2020;44:27.
- 14. Chaudhary JK, Rath PC. A simple method for isolation, propagation, characterization, and differentiation of adult mouse bone marrow-derived multipotent mesenchymal stem cells. J Cell Sci Ther 2017;8:261.
- Leary S, Underwood W, Anthony R, et al. AVMA guidelines for the euthanasia of animals: 2020 edition. American Veterinary Medical Association. 2020.
- 16. Soleimani M, Nadri S. A protocol for isolation and culture of mesenchymal stem cells from mouse bone marrow. Nat Protoc 2009;4:102-6.
- 17. Katsares V, Petsa A, Felesakis A. A Rapid and Accurate Method for the Stem Cell Viability Evaluation: The Case of the Thawed Umbilical Cord Blood Lab Med 2009:40:557–60.
- 18. El-Amir Ahmad Ghanayem Y, Ahmad Ashour F, Ahmad Rashed L, et al. The role of bone marrow derived mesenchymal stem cells in attenuation of renal failure in adult male albino rats. Al-Azhar Medical Journal 2016;45:135-48.
- Sahu BD, Kuncha M, Sindhura GJ, et al. Hesperidin attenuates cisplatin-induced acute renal injury by decreasing oxidative stress, inflammation and DNA damage. Phytomedicine 2013;20:453-60.
- Khan MH, Parvez S. Hesperidin ameliorates heavy metal induced toxicity mediated by oxidative stress in brain of Wistar rats. J Trace Elem Med Biol 2015;31:53-60.
- Young DS, Friedman RB, Washington DC. Effects of disease on clinical laboratory Tests. Clinical Chemistry2002. p. 682-3.
- Rifai N. Tietz Fundamentals of Clinical Chemistry and Molecular Diagnostics. 8th ed2018.
- 23. Suvarna SK, Layton C, Bancroft JD. Bancroft's theory and practice of histological techniques. 8th ed. China: Elsevier Ltd; 2019.
- 24. Gibson-Corley KN, Olivier AK, Meyerholz DK. Principles for valid histopathologic scoring in research. Vet Pathol 2013;50:1007-15.
- Frost AR, Sparks D, Grizzle WE. Methods of antigen recovery vary in their usefulness in unmasking specific antigens in immunohistochemistry. Appl Immunohistochem Mol Morphol 2000;8:236-43.
- 26. Mohamed RH, Youssef YM, EL-Kafrawy MH. Effect of Cisplatin on the Kidney of the Albino Rat and Possible

- Protective Role of Vitamin C. Med J Cairo Univ 2019;87: 547-55.
- 27. El-Kordy EA. Effect of Suramin on Renal Proximal Tubular Cells Damage Induced by Cisplatin in Rats (Histological and Immunohistochemical Study). J Microsc Ultrastruct 2019;7: 153-64.
- 28. Mohamed ME, Abduldaium YS, Younis NS. Ameliorative effect of linalool in cisplatin-induced nephrotoxicity: the role of HMGB1/TLR4/NF-κB and Nrf2/HO1 pathways. Biomolecules 2020:10:1488.
- 29. Ning Y, Shi Y, Chen J, et al. Necrostatin-1 Attenuates Cisplatin-Induced Nephrotoxicity Through Suppression of Apoptosis and Oxidative Stress and Retains Klotho Expression. Front Pharmacol 2018;9:384.
- 30. Kumar M, Dahiya V, Kasala ER, et al. The renoprotective activity of hesperetin in cisplatin induced nephrotoxicity in rats: Molecular and biochemical evidence. Biomed Pharmacother 2017;89:1207-15.
- 31. Liu D, Cheng F, Pan S, et al. Stem cells: a potential treatment option for kidney diseases. Stem Cell Res Ther 2020;11:249.
- Elshama S, Abdalla ME, Mohamed AM. Role of Natural antioxidants in treatment of toxicity. Journal of Toxicololgy Analysis 2018;1:3-7.
- Dennis JM, Witting PK. Protective Role for Antioxidants in Acute Kidney Disease. Nutrients 2017;9.
- 34. Zhao L, Han F, Wang J, et al. Current understanding of the administration of mesenchymal stem cells in acute kidney injury to chronic kidney disease transition: a review with a focus on preclinical models. Stem Cell Res Ther 2019;10:385.
- 35. Ghaneialvar H, Soltani L, Rahmani HR, et al. Characterization and Classification of Mesenchymal Stem Cells in Several Species Using Surface Markers for Cell Therapy Purposes. Indian J Clin Biochem 2018;33:46-52.
- 36. Wu L, Rong C, Zhou Q, et al. Bone Marrow Mesenchymal Stem Cells Ameliorate Cisplatin-Induced Renal Fibrosis via miR-146a-5p/Tfdp2 Axis in Renal Tubular Epithelial Cells. Front Immunol 2020;11:623693.
- 37. Mata-Miranda MM, Bernal-Barquero CE, Martinez-Cuazitl A, et al. Nephroprotective Effect of Embryonic Stem Cells Reducing Lipid Peroxidation in Kidney Injury Induced by Cisplatin. Oxid Med Cell Longev 2019;2019:5420624.

- 38. Stavely R, Nurgali K. The emerging antioxidant paradigm of mesenchymal stem cell therapy. Stem Cells Transl Med 2020;9:985-1006.
- 39. Liao N, Shi Y, Wang Y, et al. Antioxidant preconditioning improves therapeutic outcomes of adipose tissue-derived mesenchymal stem cells through enhancing intrahepatic
- engraftment efficiency in a mouse liver fibrosis model. Stem Cell Res Ther 2020;11:237.
- 40. Zahran F, Nabil A, El Karef A. Effect of antioxidants and mesenchymal stem cells on cisplatin induced renal fibrosis in rats. J Stem Cell Res Ther 2016;1:150-8.